

Bilateral multifocal *pseudomonas aeruginosa* keratitis in a contact lens-wearing diabetic patient treated with a custom compounded 5% imipenem-cilastatin topical solution

Arzu Taskiran Comez, MD; Aydin Yildiz, MD

Department of Ophthalmology, School of Medicine, Canakkale Onsekiz Mart University, Canakkale, Turkey

Abstract

Pseudomonas aeruginosa is a devastating agent of fulminant keratitis in contact lens-wearers, immunosuppressive patients, and refractive surgery patients which may lead to substantial loss of vision, and in severe cases, blindness. In this case report, a 30-year-old diabetic contact lens wearer who had history of sleeping with lenses and prolonged use of the same contact lens presented with multiple foci of keratitis in each eye. No pathogen was detected from corneal scrapings, but the contact lenses and the contact lens case were culture positive for *Pseudomonas aeruginosa.* The keratitis was only partially responsive to topical fortified ceftazidime, topical fortified vancomycin, and topical fluconazole. A decision was made to switch to topical imipenemcilastatin due to the multiple risk factors, including diabetes, contact lens overuse, and bilateral multifocal corneal involvement, after which the keratitis resolved. Topical imipenem-cilastatin may be a successful alternative treatment in patients with Pseudomonas keratitis who do not respond to conventional antibiotic therapy.

Introduction

Pseudomonas Aeruginosa is a devastating agent of fulminant keratitis in contact lens-wearers, immunosuppressive patients, and refractive surgery patients which may lead to substantial loss of vision, and in severe cases, blindness.¹⁻⁶

Contact lens-related *Pseudomonas* keratitis is more frequent in patients who betray hygienic rules for lens solutions and lens storage cases and who sleep with lenses. Corneal scarring may occur due to keratitis and in fulminant cases. Furthermore, corneal perforation may lead to endophthalmitis. Isolation of the pathogen and its antibiotic susceptibility should be performed in order to prescribe the appropriate antibacterial treatment.

In this case report, a 30-year-old type 1 diabetic, contact lens wearer presented with bilateral simultaneous multifocal *Pseudomonas* keratitis who was successfully treated with topical imipenemcilastatin drops.

Case Report

A 30-year old female patient presented complaining of blurred vision in both eyes for one week, with no improvement after 10 days of taking

Correspondence:

Arzu Taskiran Comez, MD
Eye Department, Conakkale Onsekiz Mart University
Pamira Park Su evleri No 2
Guzelyali - Canakkale, Turkey
E-mail: arzucomez@yahoo.com

Contributions: All authors contributed ed Accepted for Publication: March 5, 2020
This work is licensed under a Creative Contribution of Non-Commercial 3.0 License (CC BY-NC 3)
©Copyright Comez and Yildiz, 2020.

Conflict of Interest: The authors report no conflicts of interest. Contributions: All authors contributed equally. Accepted for Publication: March 5, 2020
This work is licensed under a Creative Commons Attribution Non-Commercial 3.0 License (CC BY-NC 3.0).

©Copyright Comez and Yildiz, 2020.
Licensee Ophthoscience Publishers, USA



Phone: (90) 533-420-2430

eye reports er

topical moxifloxacin drops she had received elsewhere. The patient has had well-controlled type 1 diabetes for 11 years treated with insulin with HbA1c and blood sugar in normal ranges. The patient had a history of wearing the same contact lens for prolonged periods of time, including the 9 consecutive months preceding her presentation and with sleeping with the lens for several nights in a row.

On clinical examination, her visual acuity was 20/40 in the right eye and hand-motions in the left eye. Slit-lamp biomicroscopy disclosed multiple foci of keratitis, particularly in the superior half of each cornea, with each satellite-like lesion staining with fluorescein. Peripheral corneal thinning and ciliary injection in both eyes were also observed (Figure 1).

The patient was hospitalized and treated with topical fortified ceftazidime, topical fortified vancomycin, and topical fluconazole, along with cyclopentolate and non-preserved artificial tears. Corneal scrapings were sent to microbiology for gram

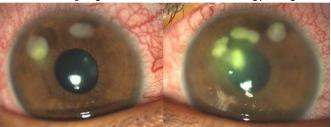

Figure 1
Upon presentation, slit-lamp biomicroscopy demonstrated bilateral multiple foci of keratitis (right eye on left, left eye on right).

staining, direct microscopic examination, and culture for bacteria and fungi. No pathogen was detected from the corneal scrapings, but the contact lenses and contact lens case were culture positive for *Pseudomonas aeruginosa*. The antibiotic susceptibility of the pathogen was reported as: resistant to gentamycin, levofloxacin, intermediateresistant to ciprofloxacin, amikacin, tobramycin, aztreonam, and susceptible to piperacillin, colistin, imipenem, meropenem and cefepime.

On the 7th day of the treatment, only partial and limited response to the fortified ceftazidime and vancomycin treatment was observed. A decision was made to switch to topical imipenem-cilastatin due to the multiple risk factors, including diabetes, contact lens overuse, and bilateral multifocal corneal involvement. Fifty mg of imipenem-cilastatin (Tienam, MSD, Turkey) was compounded with 10 ml of distilled water and pH balanced to obtain a 5% concentration imipenem-cilastatin topical solution.

One drop of the imipenem-cilastatin solution was instilled hourly in each eye for the first 48 hours and then instilled in each eye every 2 hours; thereafter, the frequency was reduced according to the clinical response. The ulcer was considered to be healed once there was corneal epithelialization and resolution of the infiltrate and inflammation. On 6th day of the imipenem-cilastatin therapy, the keratitis foci were found to be smaller and clearer (Figure 2). On the 25th day of the treatment, the corneal epithelium of

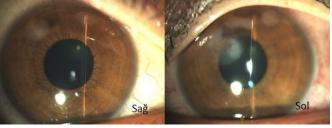

Figure 2

On the 6th day after initiation of topical imipenem-cilastin therapy, slit-lamp biomicroscopy demonstrated that the bilateral multiple foci of keratitis had become smaller and clearer (right eye on left, left eye on right).

both eyes was intact, and the final best-corrected visual acuity was 20/30 in the right and 20/60 in the left eye. Small, superficial, lightly opacified corneal scars persisted in the superior half of the both corneas.

Discussion

Pseudomonas Aeruginosa is a frequent pathogen in contact lens related keratitis.^{1,5} Although it is reported that a corneal epithelial defect is needed for



eye reports er

this pathogen to enter the cornea to cause an infection, in a study performed in rats, it was shown that pseudomonas forms a biofilm layer in the posterior surface of the contact lens, which may lead to keratitis in the absence of corneal injury.⁶⁻⁸ It is also known that contact lenses, lens storage boxes, and lens solutions may also act as reservoirs for microorganisms.⁹

Bad hygiene and sleeping with contact lenses increases the risk of corneal infection between 9- and 15-fold, especially with contact lenses that are worn over a prolonged period of time.⁵⁻¹¹ Punit, et al. reported that the risk of infection in patients sleeping with contact lenses is 20 times more than in patients wearing daily contact lenses.¹² Diabetic patients are more prone to bacterial infections due to the pre-existing immunodeficiency associated with the diabetes; also, diabetic infections are more resistant to conventional therapies requiring more complex therapies.¹³

Antibiotic resistance is an important global problem because of widespread usage of antibiotics, often unnecessarily.¹⁴ The unnecessary use of antibiotics results in antibiotic resistance, including the particular development of multidrug-resistant strains of *Pseudomonas aeruginosa* which may result in in fulminant infections.¹⁵ For these reasons, it is reasonable to switch to new treatment modalities in diabetic patients with keratitis resistant to conventional therapies.¹⁶

Although *Pseudomonas aeruginosa* is generally sensitive to fluoroquinolones, Ku, et al. reported *Pseudomonas aeruginosa* strains are resistant to ciprofloxacin, gentamicin, tobramycin, and amikacin but sensitive to ceftazidime, imipenem, meropenem.¹⁷

In this case, the antibiotic susceptibility of the pathogen demonstrated sensitivity to imipenem. Because of limited response to ceftazidime and vancomycin, we switched to imipenem. Very recently, studies reported treating multidrug resistant *Pseudomonas* keratitis with topical piperacillin, colistin, and meropenem, antibiotics which are not

ordinarily used in ophthalmology.¹⁸⁻²¹ Imipenem is available in a combined injectable form with cilastatin. Topical imipenem (0.5%) therapy was found to be successful in Pseudomonas keratitis in a rat model.²² A recent study by Castro, et al. points out the necessity of developing stable forms of fortified imipenem drops with high drug concentrations because commercial eye drops are no longer effective in most cases.²³ Furthermore, Cutarelli, et al. reported that topically used imipenem was less toxic in rabbit corneal epithelial cell cultures than vancomycin, teicoplanin, and mupirocin.24 Although the use of imipenem in eye infections is rare, it should always be an option for fulminant infections unresponsive to conventional therapies and in general should not be started as primary therapy. In the current case with multiple risk factors, such as diabetes, young age, simultaneous bilateral and multifocal involvement, we switched to topical imipenem-cilastatin therapy with successful result.

References

- 1. Taher EE, Mahmoud NF, Negm S, et al. Severe, sight threatening microbial keratitis: coinfection of acanthamoeba and Pseudomonas in contact lens associated keratitis. Advances in Environmental Biology 2016; 10: 231–240.
- 2. Lakhundi S, Siddiqui R, Khan NA. Pathogenesis of microbial keratitis. Microbial Pathogenesis 2017; 104: 97-109.
- 3. Yeung KK, Forister JF, Forister EF, et al. Compliance with soft contact lens replacement schedules and associated contact lens-related ocular complications: the UCLA Contact Lens Study. Optometry 2010; 81(11): 598-607.
- 4.Pachigolla G, Blomquist P, Cavanagh HD. Microbial keratitis pathogens and antibiotic susceptibilities: a 5-year review of cases at an urban country hospital in North Texas. Eye and Contact Lens. 2007; 33: 45–49.
- 5. Mah-Sadorra JH, Yavuz SG, Najjar DM, et al. Trends in contact lens-related corneal ulcers. Cornea. 2005; 24(1): 51–58.





- 6. Marquart M, O'Callaghan R. Infectious keratitis: secreted bacterial proteins that mediate corneal damage. Journal of Ophthalmology 2013; 36: 90-94.
- 7. Li YC, Zeldovich A, Chua BJ, et al. Hazardous contact: a case of visual loss following Pseudomonas keratitis from novelty contact lens wear. Medical Journal of Australia 2006; 185: 173-174.
- 8.Evans D, Fleiszig S. Why does the healthy cornea resist pseudomonas aeruginosa infection? American Journal of Ophthalmology 2013; 155: 961-970.
- 9. Sizmaz S, Bingollu S, Erdem E, et al. Polymicrobial infection of the cornea due to contact lens wear. Turkish Journal of Ophthalmology 2016; 46: 83-86.
- 10.Beattie TK, Tomlinson A. The effect of surface treatment of silicone hydrogel contact lenses on the attachment of acanthamoeba castellanii trophozoites. Eye and Contact Lens. 2009; 6: 316-319.
- Musa F, Tailor R, Gao A. Contact lens-related microbial keratitis in deployed British military personel. British Journal of Ophthalmology 2010; 94: 988-993.
- 12. Makwana P, Abulafia A, Ondhia C, et al. Severe bilateral pseudomonas keratitis exacerbated by prolonged contact lens wear. Medical Journal of Australia 2014; 201(2): 112-113.
- 13. Carey IM, Critchley JA, DeWilde S, et al. Risk of infection in type 1 and type 2 diabetes compared with the general population: a matched cohort study. Diabetes Care 2018; 41(3): 513-521.
- 14. Sharma S. Antibiotic resistance in ocular bacterial pathogens. Indian Journal of Medical Microbiology 2011;29:218-22.
- 15. Mahin SP, Gerami P, Elmi A, et al. Pseudomonas aeruginosa keratitis: passive immunotherapy with antibodies raised against divalent flagellin. Iranian Journal of Basic Medical Sciences 2019; 22(1): 58–64.

- 16. Zhou C, Chen X, Wu L, et al. Distribution of drugresistant bacteria and rational use of clinical antimicrobial agents. Experimental and Therapeutic Medicine 2016; 11(6): 2229-2232.
- 17. Ku JY, Kim P, Tong J, et al. Multiresistant pseudomonas keratitis. Clinical and Experimental Ophthalmology 2010; 38(8): 818-9.
- 18. Chew FL, Soong TK, Shin HC, et al. Topical piperacillin/tazobactam for recalcitrant pseudomonas aeruginosa keratitis. Journal of Ocular Pharmacolology and Therapeutics 2010; 26: 219–22.
- 19. Jain R, Murthy SI, Motukupally SR. Clinical outcomes of corneal graft infections caused by multi-drug resistant Pseudomonas aeruginosa. Cornea 2014; 33: 22–6.
- 20. Jain R, Murthy SI, Motukupally SR, et al. Use of topical colistin in multiple drug-resistant Pseudomonas aeruginosa bacterial keratitis. Cornea 2014; 33: 923–7.
- 21. Pande R, Bhailume PV. Use of topical meropenem in management of hospital acquired Pseudomonas ocular infections. Journal of Clinical Ophthalmolology and Research 2014; 2:23–5.
- 22. Sawusch MR, O'Brien TP, Valentine J, et al. Topical imipenem therapy of aminoglycoside-resistant pseudomonas keratitis in rabbits. American Journal of Ophthalmology 1988; 106: 77-81.
- 23. Castro Balado A, García Otero X, Zarra Ferro I, et al. 3PC-034 imipenem-fortified eye drops for the treatment of bacterial keratitis: development and characterisation. European Journal of Hospital Pharmacy 2019; 26: A52.
- 24. Cutarelli PE, Lazarus HM, Jacobs MR, et al.
 Antimicrobial activity and in vitro corneal epithelial toxicity of antimicrobial agents for gram-positive corneal pathogens. Current Eye Research. 1993; 12(7): 603-8.

